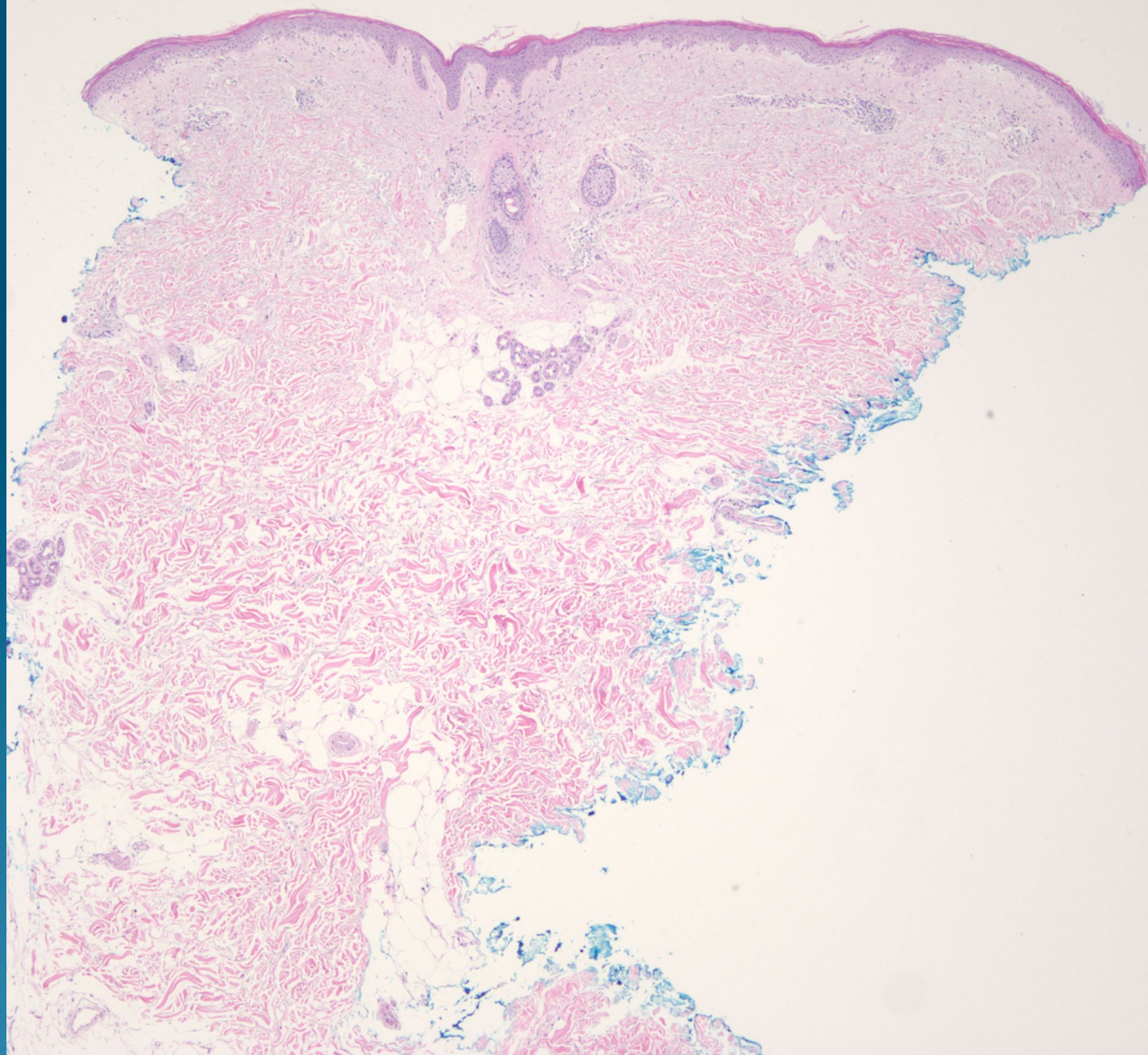
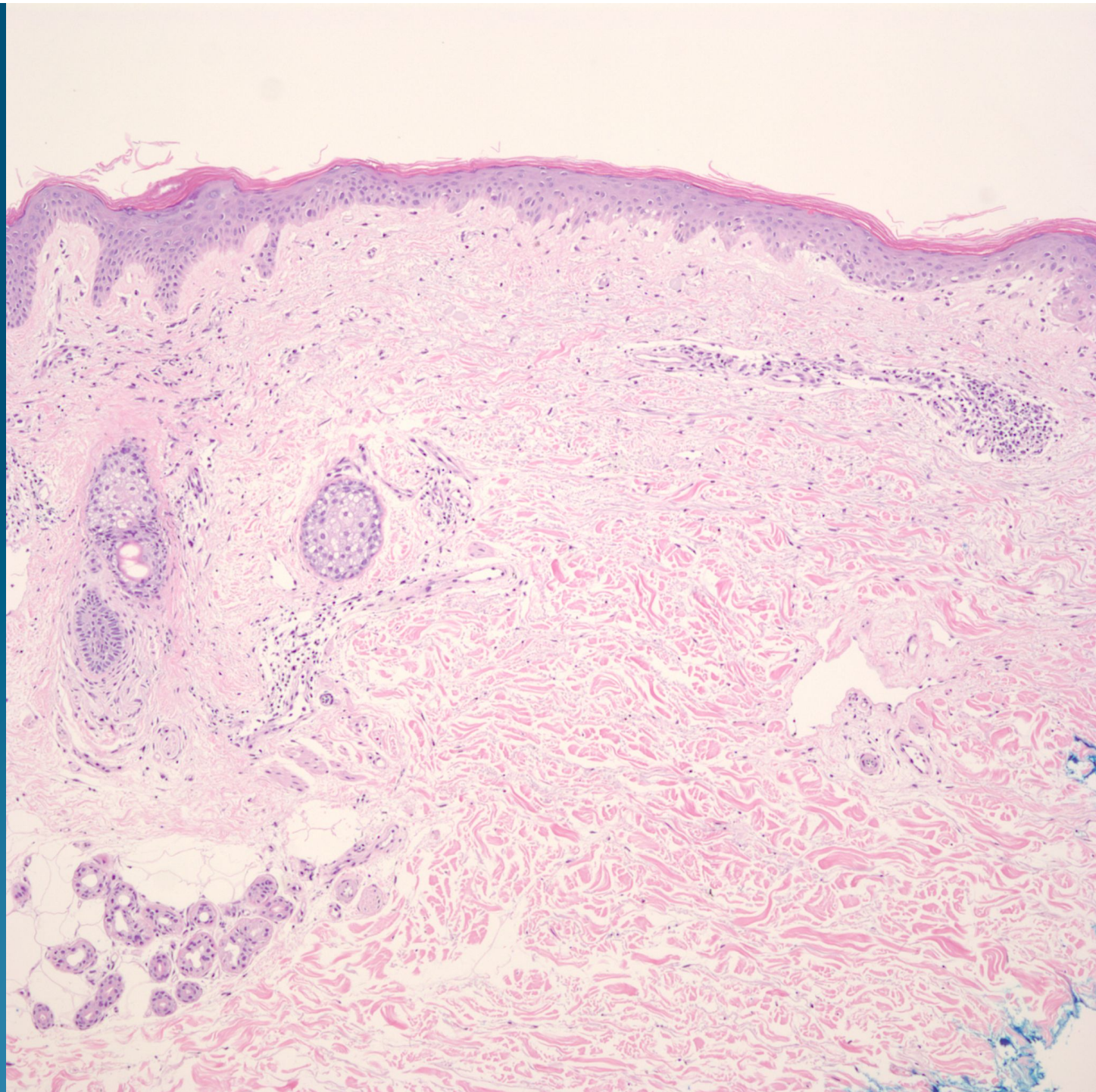
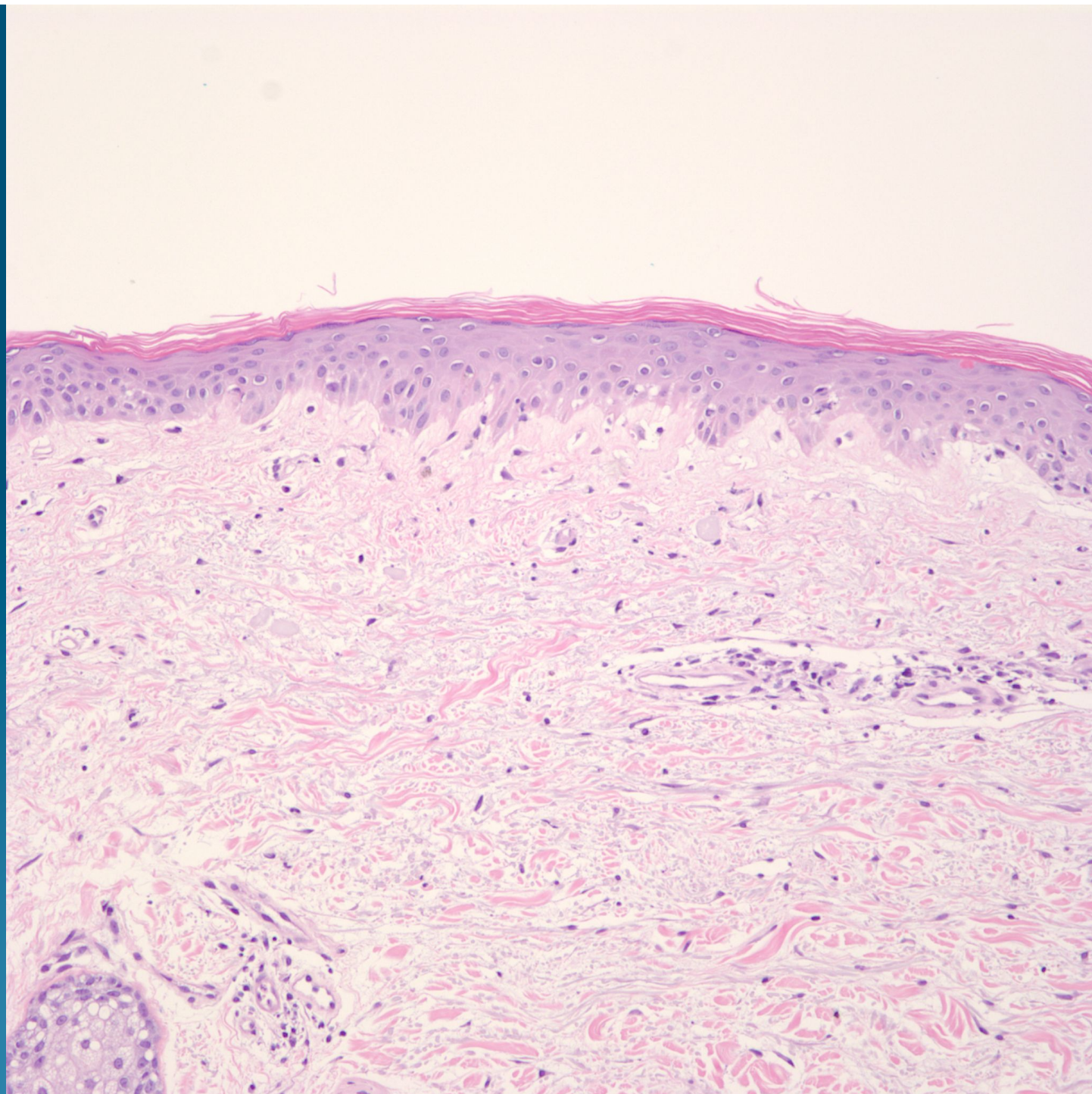
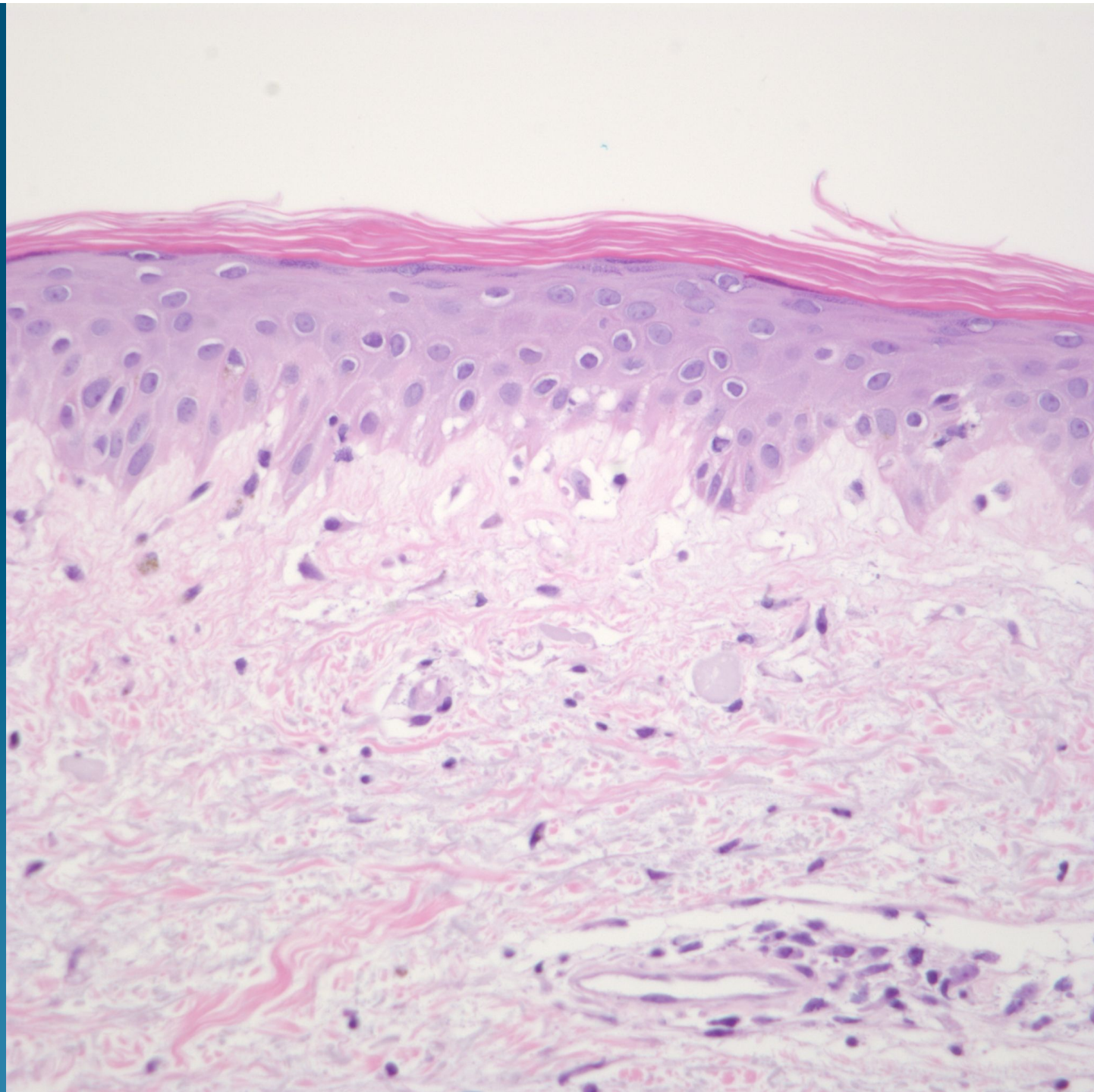
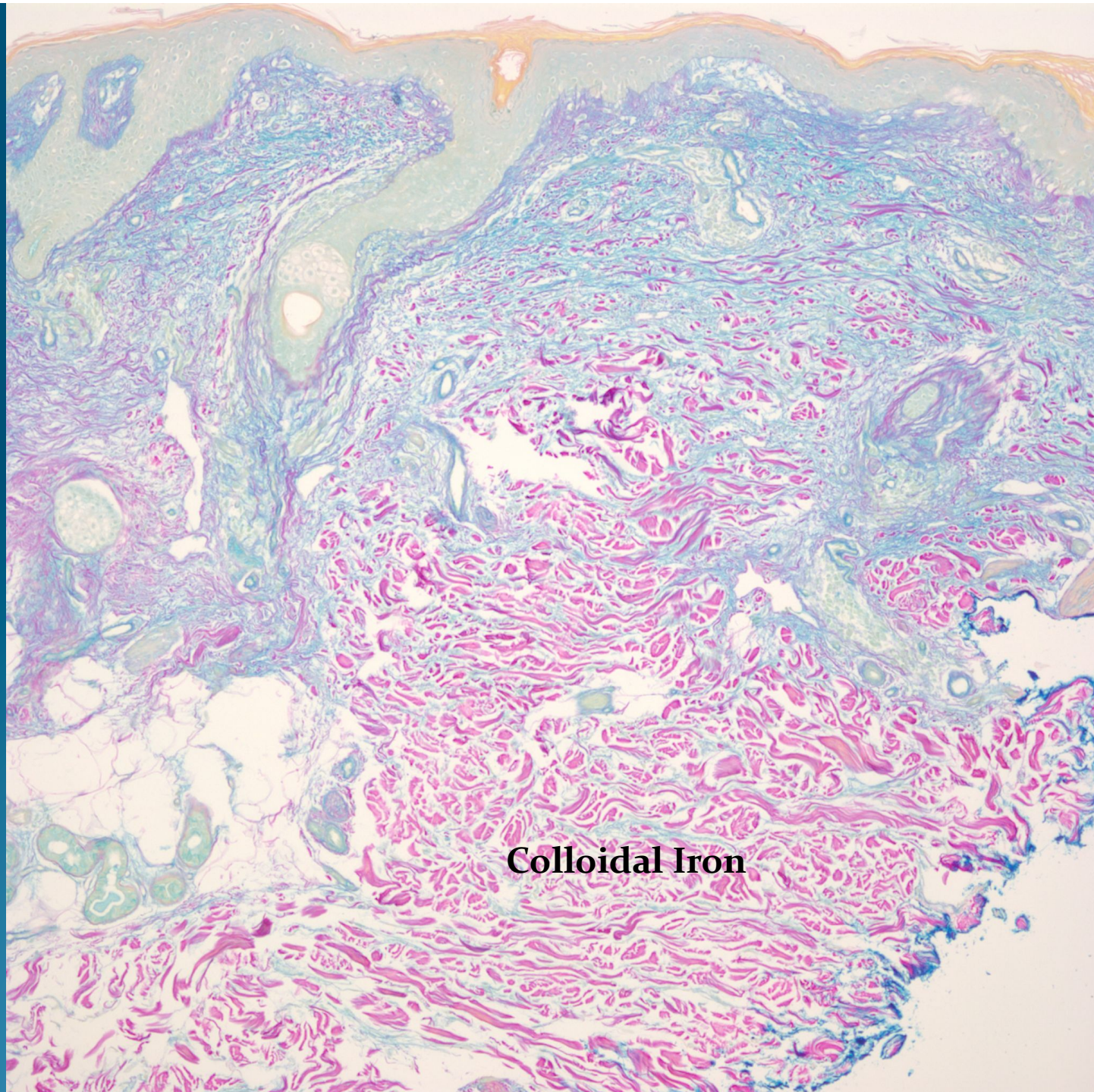










Colloidal Iron

Dermatomyositis

Cell poor
Interface
dermatitis

Scant
Inflam-
matory
Cell
infiltrate



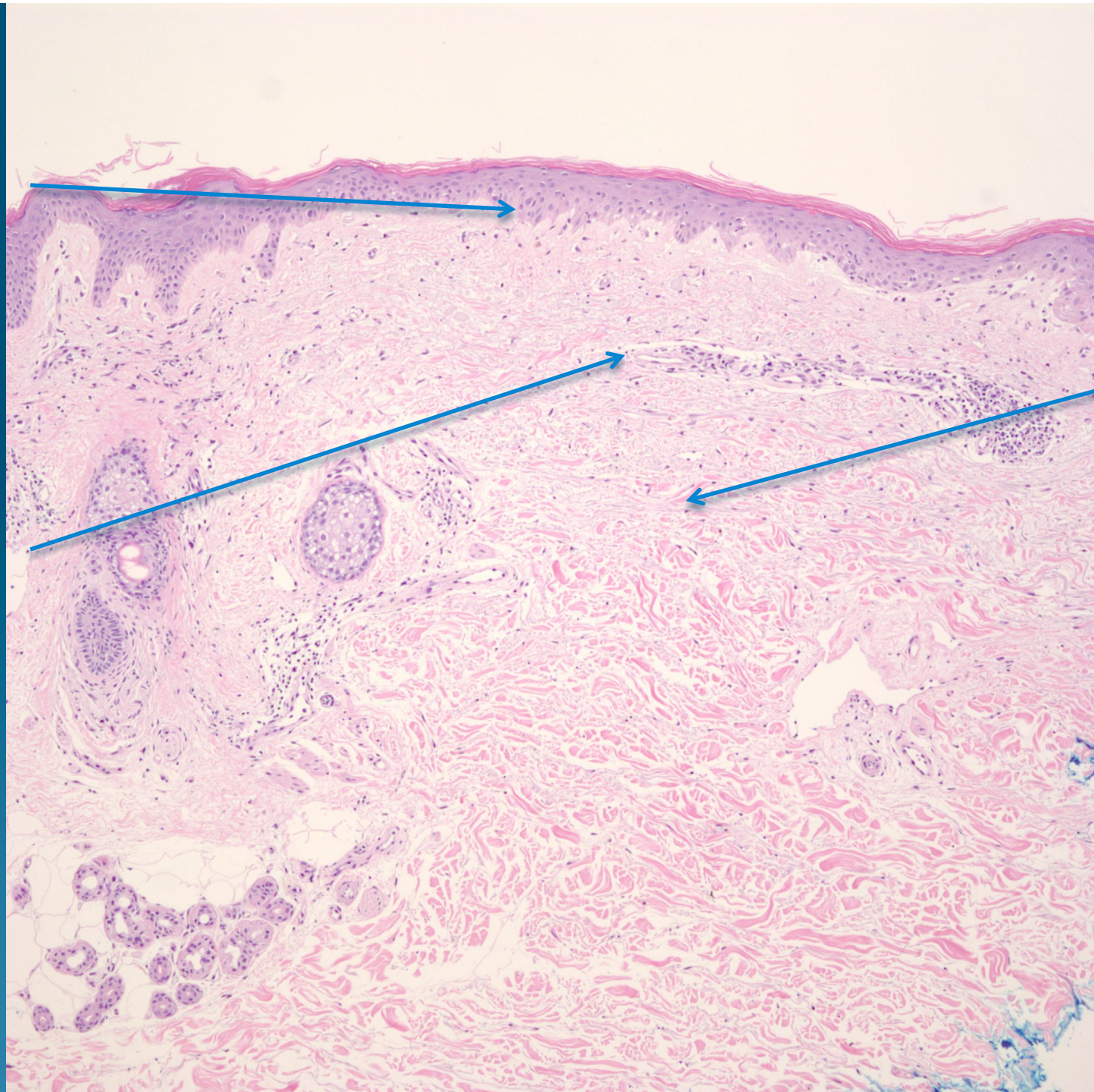

Dermal
mucinosis